

Case Report Ewha Med J 2022;45(1):17-19 https://doi.org/10.12771/emj.2022.45.1.17 eISSN 2234-2591

Pancreatic Panniculitis: A Case Report

Yoon Jin Choi[®], Min Young Lee[®], You Won Choi[®], Hae Young Choi[®], Ji Yeon Byun[®]

Department of Dermatology, Ewha Womans University College of Medicine, Seoul, Korea

Pancreatic panniculitis is a rare skin complication in which subcutaneous fat necrosis occurs in association with pancreatic disorders, most commonly acute or chronic pancreatitis. Erythematous subcutaneous nodules develop on the legs and spontaneously ulcerate or exude an oily substance. A 32-year-old Korean female patient presented with a 2-week-history of tender nodules with erythematous crusts on her left shin. She had a history of alcoholic liver cirrhosis and, 5 weeks earlier, had been diagnosed with acute pancreatitis. The histopathologic findings from a skin biopsy were consistent with lobular panniculitis, without signs of vasculitis, and diffuse fat necrosis. Basophilic calcium deposits were present in the dermis and subcutaneous fat. These findings were suggestive of pancreatic panniculitis. The skin lesion had a chronic course corresponding to repeated exacerbations of the patient's pancreatitis. Thus, in the differential diagnosis of subcutaneous nodules, clinicians should consider pancreatic panniculitis as a cutaneous manifestation of pancreatic disease. **(Ewha Med J 2022;45(1):17-19)**

Received October 6, 2021 Revised December 28, 2021 Accepted January 6, 2022

Corresponding author

Ji Yeon Byun Department of Dermatology, Ewha Womans University Mokdong Hospital, 1071 Anyangcheon-ro, Yangcheon-gu, Seoul 07985, Korea Tel: 82-2-2650-5159, Fax: 82-2-2652-6925 E-mail: jybyun@ewha.ac.kr

Key Words

Panniculitis; Acute pancreatitis; Fat necrosis

Introduction

Pancreatic panniculitis is a rare skin complication of subcutaneous fat necrosis that develops in 0.3% to 3% of patients with pancreatic disease [1]. Most patients present with tender red-brown nodules on the lower extremities. The lesions may spontaneously exude an oily material due to the liquefactive necrosis of adipocytes.

The diagnosis is based on the presence of a pancreatic disorder as determined by laboratory tests, imaging, and skin biopsy. The main histologic features are lobular fat necrosis, anuclear adipocytes with a thick, shadowy wall (ghost cells), and focal calcification with a mixed inflammatory infiltrate [2].

Here we report a rare case of pancreatic panniculitis in a patient with acute pancreatitis and a review of the related literature.

Case

A 32-year-old female was referred to our clinic for multiple tender nodules with erythematous crusts on her left shin (Fig. 1). She had a history of alcoholic liver cirrhosis and had been hospitalized multiple times for acute pancreatitis secondary to alcohol abuse. On admission to our clinic, she had acute ab-dominal pain, nausea, and vomiting. The blood examination revealed an increased leukocyte count (16,540/mm³; normal, 4,000–10,000/mm³), an elevated C-reactive protein level (7.45 mg/dL; normal, 0–0.5 mg/dL), and significantly elevated se-rum amylase (434 IU/L; normal, 28–100 IU/L) and serum lipase (2,055 U/L; normal, 13–60 U/L) levels. Computed to-mography of the abdomen revealed an increased pancreatic volume and peripancreatic infiltration extending from the head to the tail of the pancreas, consistent with a diagnosis of acute pancreatitis (Fig. 2). She was started on intravenous fluids, an-

This is an Open Access article distributed under the terms of the Creative Commons Attribution Non-Commercial License (http://creativecommons.org/licenses/by-nc/4.0) which permits unrestricted non-commercial use, distribution, and reproduction in any medium, provided the original work is properly cited.

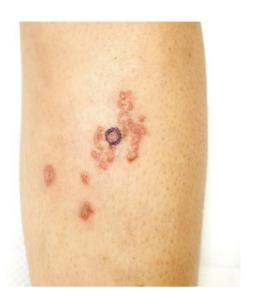

Choi YJ, et al

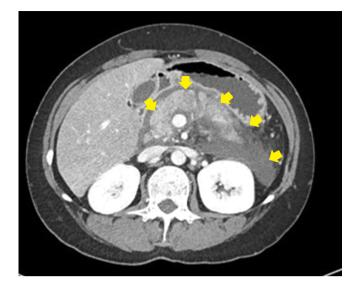

Fig. 1. Clinical images at the initial visit. Multiple tender nodules and erythematous crusted papules are seen on the patient's left shin. Written informed consent was obtained for publication of this case report and accompanying images.

Fig. 2. Computed tomography of the abdomen reveals an increased pancreatic volume and a peripancreatic infiltration (arrows) of the pancreas from head to tail. Written informed consent was obtained for publication of this case report and accompanying images.

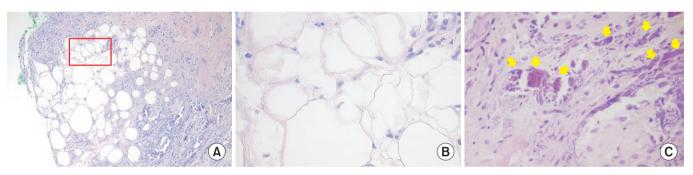

Fig. 3. Histopathologic images. (A) The biopsy shows lobular panniculitis with fat necrosis and basophilic calcium deposition in the deep dermis (H&E, ×40), (B) Focal areas of fat necrosis show anucleated adipocytes with a shadowy wall (H&E, ×400). (C) Fine basophilic calcium deposits (arrows) are present in the dermis (H&E, ×400) Written informed consent was obtained for publication of this case report and accompanying images.

tibiotics, and analgesics.

A physical examination performed at that time revealed multiple crusted red-brown subcutaneous nodules on her left lower extremity. The histopathological findings of a skin biopsy taken from a nodule included lobular panniculitis, without any signs of vasculitis, as well as diffuse fat necrosis. The latter consisted of anucleated adipocytes with shadowy cell membranes. Fine basophilic calcium deposits were present in the dermis and subcutaneous fat (Fig. 3). These findings were consistent with a diagnosis of pancreatic panniculitis.

The patient was discharged after receiving conservative

treatment for acute pancreatitis. However, she continued to consume alcohol, resulting in repeated hospitalizations due to recurrent pancreatitis. She received an intralesional injection of triamcinolone acetonide for the management of the panniculitis, but this resulted in only minimal improvement of the skin lesions, which recurred with repeated exacerbations of her pancreatic disease.

Discussion

Pancreatic panniculitis was first described by Chiari in 1883

and has since been reported in conjunction with other pancreatic pathologies, such as acute and chronic pancreatitis, pancreatic cancer, and pancreatic pseudocysts [3]. The exact etiology of pancreatic panniculitis is unknown, but the features of the disease include the release of trypsin and other pancreatic enzymes as well as increased microcirculatory permeability, with subsequent hydrolysis of neutral fat by lipase and amylase [4]. The resultant release of glycerol and free fatty acids leads to necrosis of the adipocytes and accompanying inflammatory responses. The released free fatty acids combine with calcium to form basophilic deposits. A pathogenic role of the pancreatic enzymes is supported by elevated levels of lipase and anti-lipase monoclonal antibodies within the necrotic subcutaneous tissue [5]. However, some patients with pancreatic panniculitis have normal pancreatic enzyme levels, suggesting a role for unrecognized factors in the development of the disease [4].

The histopathological hallmark of pancreatic panniculitis is the presence of "ghost cells," i.e., anucleated adipocytes with shadowy thick cell membranes. The main histologic pattern is mostly lobular panniculitis without vasculitis, but a septal pattern of panniculitis may be seen in the very early stage of the disease [5]. Fat hydrolysis followed by a reaction with calcium results in the formation of granular basophilic deposits within the cells, such that they stain positively with von Kossa stain.

The differential diagnosis of subcutaneous nodules in a patient with pancreatic panniculitis include other forms of panniculitis, such as alpha-1-antitrypsin deficiency panniculitis, erythema nodosum, erythema induratum, and polyarteritis nodosa. Skin biopsy is often needed to distinguish these conditions. Erythema nodosum can be differentiated based on its septal panniculitis pattern, seen on histopathologic examination. Patients with erythema induratum and polyarteritis nodosa typically present with vasculitis in addition to panniculitis. The histologic features of alpha-1-antitrypsin deficiency panniculitis resemble those of lobular panniculitis with neutrophil infiltration, but extensive enzymatic fat necrosis with saponification and calcium deposits is lacking [6].

The treatment of pancreatic panniculitis is mainly supportive and depends primarily on managing the underlying pancreatic disease. In acute pancreatitis, the skin lesions usually resolve when the inflammation subsides. In patients with pancreatic cancer, the skin lesions tend to be more persistent, requiring surgical excision of the tumor followed by resolution of the skin lesions in some patients [7]. In our patient, the underlying necrotizing pancreatitis recurred, further aggravating the chronic disease course, such that the skin lesions did not show remarkable improvement.

In summary, pancreatic panniculitis is a rare skin manifestation of subcutaneous fat necrosis. To the best of our knowledge, only 10 cases have been reported in the Korean literature [8].

References

- 1. Rongioletti F, Caputo V. Pancreatic panniculitis. *G Ital Dermatol Venereol* 2013;148:419-425.
- Guanziroli E, Colombo A, Coggi A, Gianotti R, Marzano AV. Pancreatic panniculitis: the "bright" side of the moon in solid cancer patients. *BMC Gastroenterol* 2018;18:1.
- 3. Lee WS, Kim MY, Kim SW, Paik CN, Kim HO, Park YM. Fatal pancreatic panniculitis associated with acute pancreatitis: a case report. *J Korean Med Sci* 2007;22:914-917.
- Patel R, Khan A, Naveed S, Brazleton J, Wilcox M. Pancreatic panniculitis: a rare manifestation of acute pancreatitis. *J Pancreas* 2015;16:303-306.
- Laureano A, Mestre T, Ricardo L, Rodrigues AM, Cardoso J. Pancreatic panniculitis: a cutaneous manifestation of acute pancreatitis. *J Dermatol Case Rep* 2014;8:35-37.
- Lyon MJ. Metabolic panniculitis: alpha-1 antitrypsin deficiency panniculitis and pancreatic panniculitis. *Dermatol Ther* 2010;23:368-374.
- Heykarts B, Anseeuw M, Degreef H. Panniculitis caused by acinous pancreatic carcinoma. *Dermatology* 1999;198:182-183.
- Kim EJ, Chu MS, Sohn KC, Cho DH, Na GH, Kim HC, et al. Pancreatic panniculitis in patients with chronic pancreatitis: case report and review of literature. *Korean J Gastroenterol* 2017;69:83-86.