Images and Solution

Ewha Med J 2024;47(1):e9 https://doi.org/10.12771/emj.2024.e9 eISSN 2234-2591







Received Nov 7, 2023 Accepted Dec 22, 2023

Corresponding author

Ji Yeon Byun
Department of Dermatology, Ewha
Womans University College of Medicine,
1071 Anyangcheon-ro, Yangcheon-gu,
Seoul 07985, Korea
Tei: 82-2-2650-5160
Fax: 82-2-2652-6925
E-mail: jybvun@ewha.ac.kr

Disseminated cutaneous gout: a rare manifestation of gout

Yoon Jin Choio, Ji Yeon Byuno, You Won Choio, Hae Young Choio

Department of Dermatology, Ewha Womans University College of Medicine, Seoul, Korea

A 51-year-old man presented with multiple inflammatory skin lesions on both lower legs that had developed 3 weeks prior. He had a 15-year history of gout and stage 3 chronic kidney disease. Upon physical examination, multiple yellowish, firm papulonodules with evidence of suppuration were noted on his shins, calves, knees, and ankles (Fig. 1). A skin biopsy revealed well-circumscribed deposits of pinkish, amorphous material in the deep dermis, surrounded by histiocytic infiltration and a fibrous reaction. Von Kossa staining did not show any calcium deposition (Fig. 2). The patient was diagnosed with disseminated cutaneous gout, and the skin lesions were treated symptomatically with topical steroids and oral antihistamines.

Gout is a chronic disease characterized by the deposition of monosodium urate (MSU) crystals, which form when urate concentrations are elevated [1]. These MSU crystals can accumulate in joints, bones, and various body tissues, including the skin and soft tissues. The disease can be

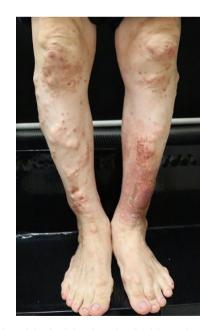

Fig. 1. Multiple yellowish, firm papulonodules had developed on both lower legs. Some lesions showed acute suppuration.

© 2024 Ewha Womans University College of Medicine and Ewha Medical Research Institute
This is an Open Access article distributed under the terms of the Creative Commons Attribution Non-Commercial License (http://creativecommons.org/licenses/by-nc/4.0) which permits unrestricted non-commercial use, distribution, and reproduction in any medium, provided the original work is properly cited



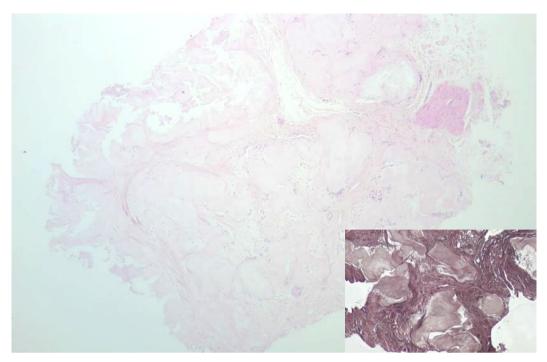

Fig. 2. Well-circumscribed deposition of pinkish amorphous materials was noticed in the deep dermis. Histiocytic infiltration and fibrous reaction were observed surrounding the amorphous materials (hematoxylin and eosin, ×40). Inlet, Von Kossa staining showed no calcium deposition (×100).

categorized into four clinical stages: asymptomatic hyperuricemia, acute gout, intercritical gout (the period between gouty attacks), and chronic tophaceous gout [2]. Chronic tophaceous gout typically emerges after a decade or more of recurrent polyarticular gout. Gouty tophi are deposits of MSU crystals in and around joints, as well as in soft tissues. Cutaneous deposition of MSU crystals is commonly observed over joints or on the ears. Disseminated cutaneous gout is an uncommon skin manifestation of gout, characterized by widespread dermal or subcutaneous tophi that develop at extra-articular sites [3].

The gold standard for diagnosing gout is the identification of negatively birefringent, needle-shaped MSU crystals in synovial fluid or tophi. However, the formalin fixation of skin biopsy specimens can result in the dissolution of crystals, which means that MSU deposition typically appears as pink, amorphous material in routine histological examinations. Alcohol fixation is required for the preservation and identification of the urate crystals [4].

Ethics statement

Informed consent for publication of the images was obtained from the patient.

ORCID

Yoon Jin Choi: https://orcid.org/0000-0002-0375-0312 Ji Yeon Byun: https://orcid.org/0000-0003-4519-9474 You Won Choi: https://orcid.org/0000-0001-6315-3889 Hae Young Choi: https://orcid.org/0000-0003-3460-2539

Authors' contributions

Conceptualization: Byun JY, Choi YW, Choi HY Investigation: Choi YJ Writing – original draft: Byun JY



Writing - review & editing: Choi YJ, Byun JY, Choi YW, Choi HY

Conflict of interest

Ji Yeon Byun serves as the Vice Editor-in-Chief of the *Ewha Medical Journal*, but had no role in the decision to publish this article. No other potential conflict of interest relevant to this article was reported.

Funding

Not applicable.

Data availability

Not applicable.

Acknowledgments

Not applicable.

Supplementary materials

Not applicable.

References

- 1. Dalbeth N, Merriman TR, Stamp LK. Gout. Lancet 2016;388(10055):2039-2052.
- Fairley JA, Aronson AB. Calcium and other mineral deposition disorders. In: Kang S, Amagai M, Bruckner AL, Enk AH, Margolis
 DJ, McMichael AJ, Orringer JS, editors. Fitzpatrick's dermatology. 9th ed. New York: McGraw Hill Education; 2019. p. 23132316.
- 3. Pradhan S, Sinha R, Sharma P, Sinha U. Atypical cutaneous presentation of chronic tophaceous gout: a case report. *Indian Dermatol Online J* 2020;11(2):235-238.
- 4. Guzman R, DeClerck B, Crew A, Peng D, Adler BL. Disseminated cutaneous gout: a rare manifestation of a common disease. Dermatol Online J 2020;26(1):4.